La cage thoracique et les côtes



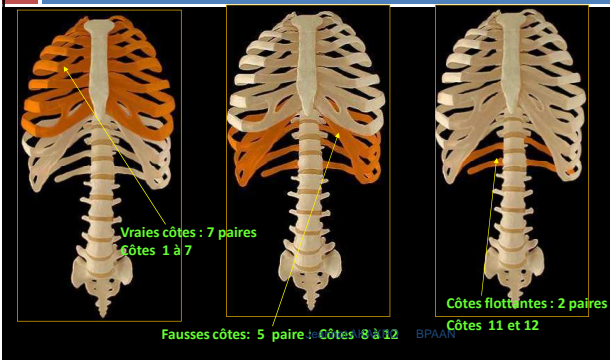

La cage thoracique et le sternum.



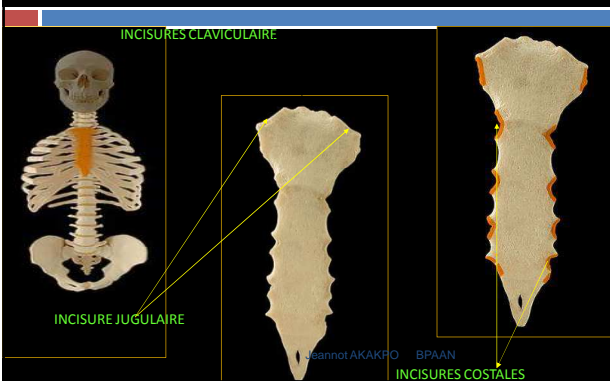

La cage thoracique et le sternum.



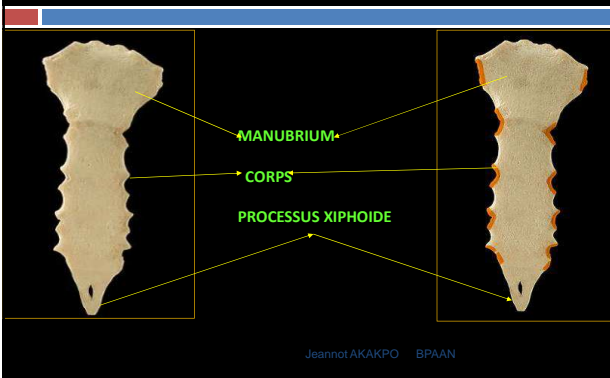

Les os du cou, du dos et du bassin.



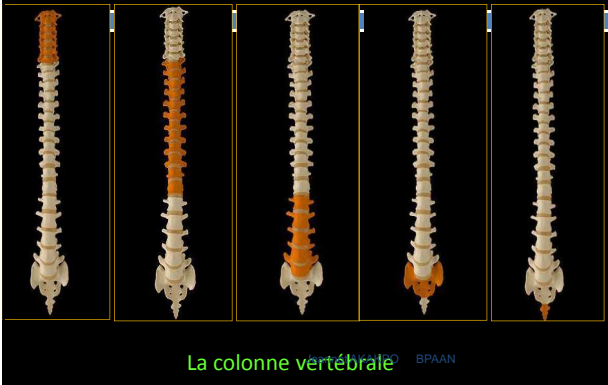

La colonne vertébrale

- Les vertèbres
 - Vertèbres cervicales : 7
 - Vertèbres thoraciques : 12
 - Vertèbres lombaires: 5
 - Vertèbres sacrées: 5
 - Vertèbres coccygiennes: 3-5
- Les charnières
 - Charnière 1: cranio-cervicale
 - Charnière 2: cervico-thoracique
 - Charnière 3: thoraco-lombale
 - Charnière 4: lombo-sacrée
 - Charnière 5 : sacro-coccygiennes

La colonne vertébrale: déviations

- Lordoses : courbure de la colonne vers l'avant
 - cervicale: rachis cervical
 - lombaire: rachis lombaire
- Cyphoses : courbure vers l'arrière
 - dorsale ou thoracique: rachis thoracique
 - sacrale: sacrum et coccyx

Jeannot AKAKPO BPAAN

Les os de la colonne vertébrale



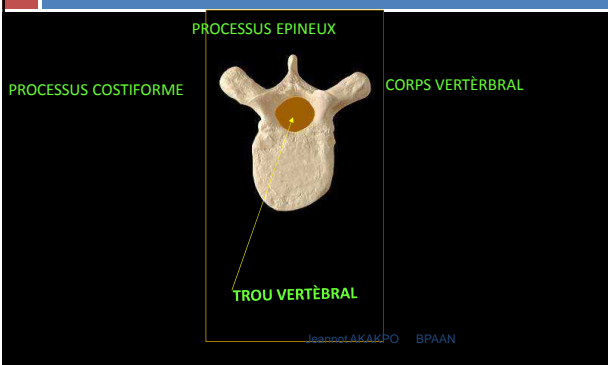

Les os de la colonne vertébrale.



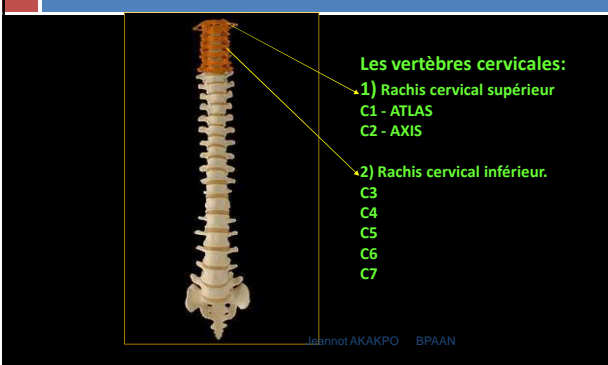

Les os de la colonne vertébrale.



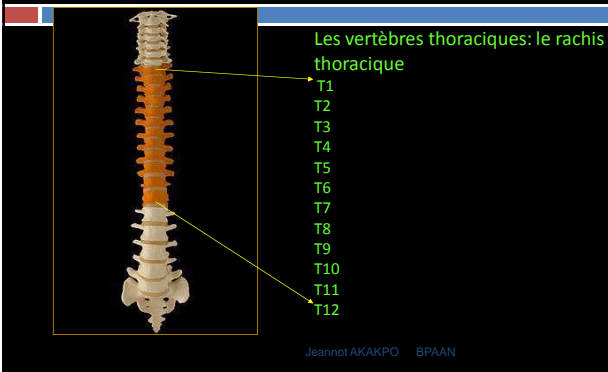

Les os de la colonne vertébrale.



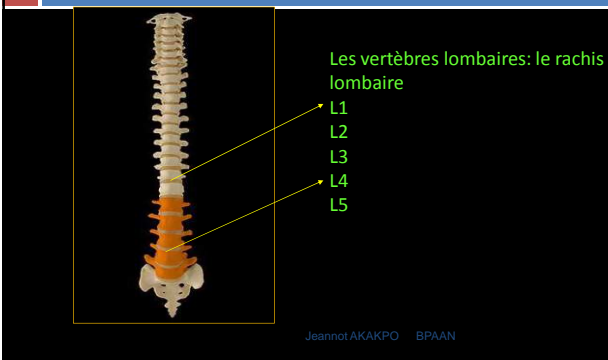

Les os du bassin: sacrum et le coccyx



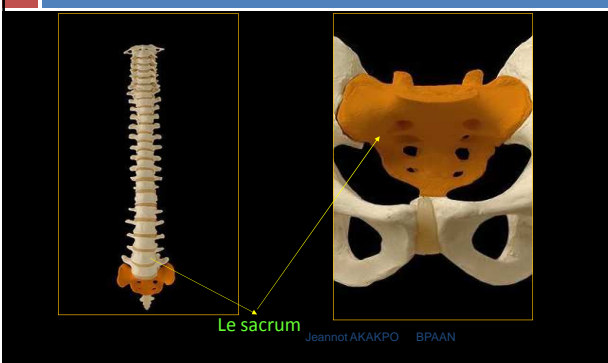

Les os du bassin: sacrum et coccyx



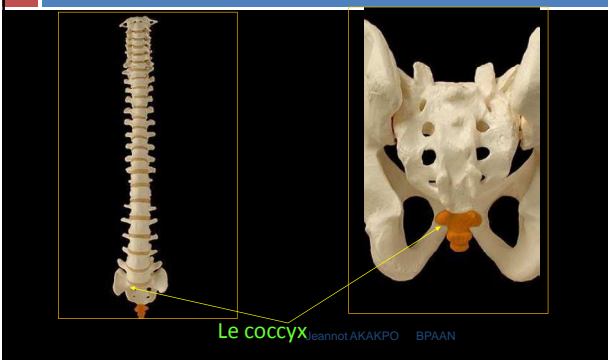

Les os du bassin: os coxal



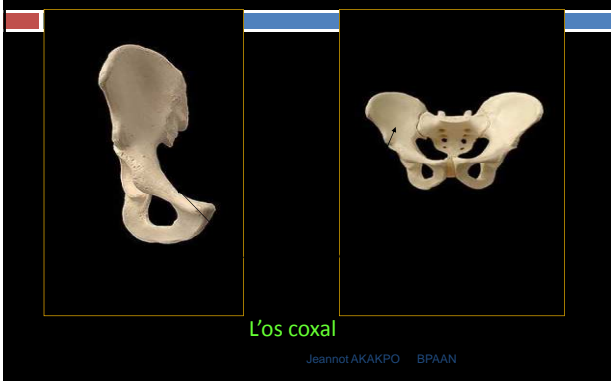

Les os du bassin.



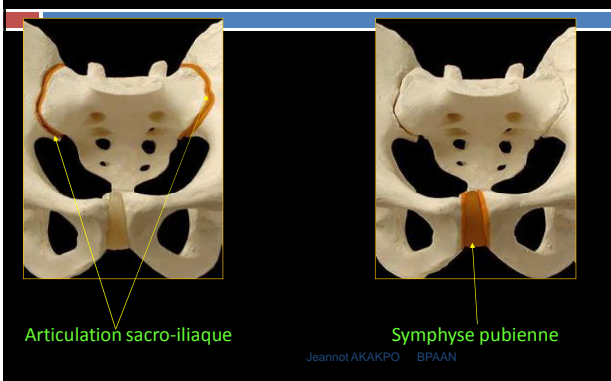

Les os de l'épaule



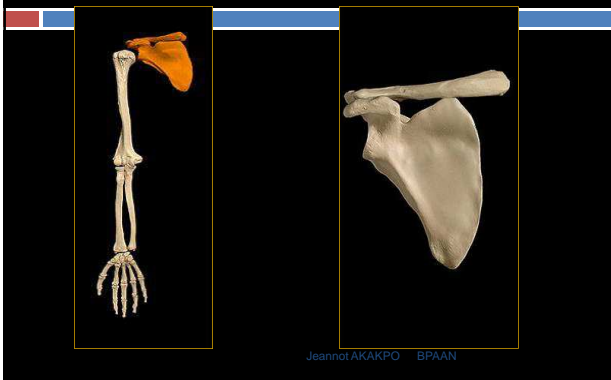

Les os de l'épaule



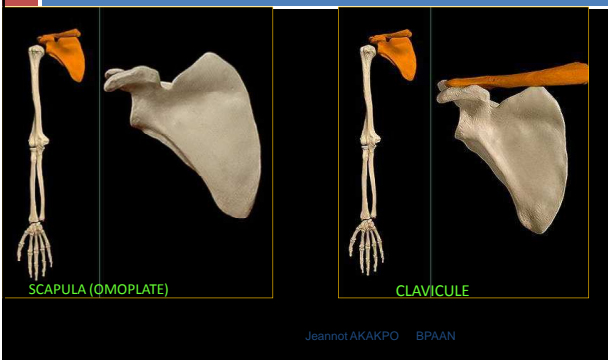

Les os de l'épaule



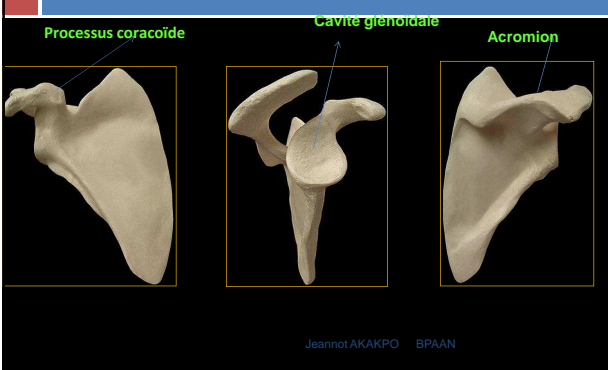

Les os du membre supérieur



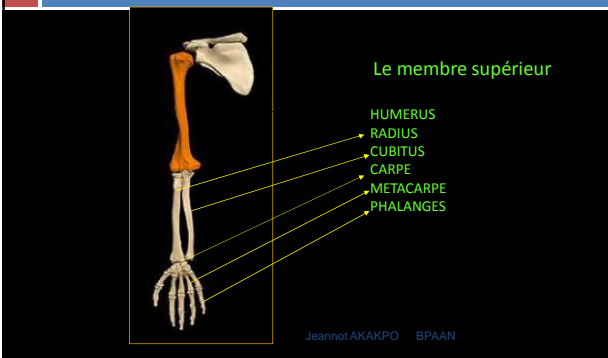

Les os du membre supérieur: le bras



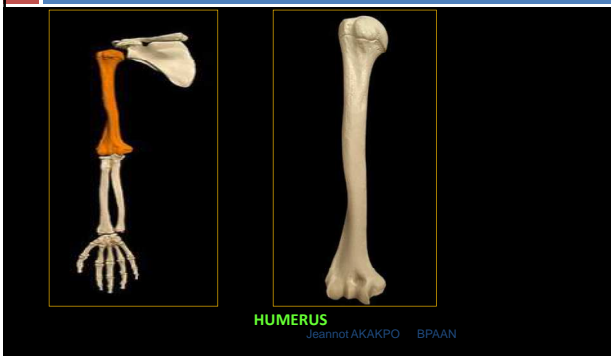

Les os du membre supérieur: l'avant bras



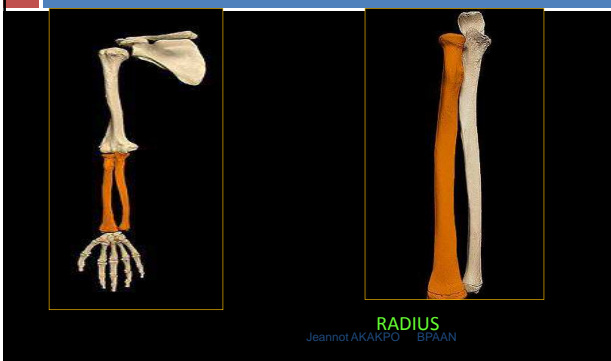

Les os du membre supérieur: l'avant bras



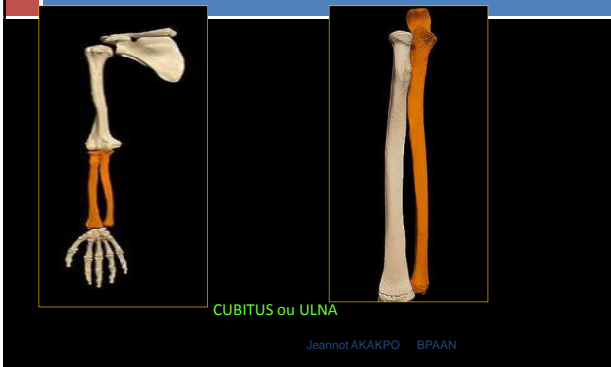

Les os du membre supérieur: le main



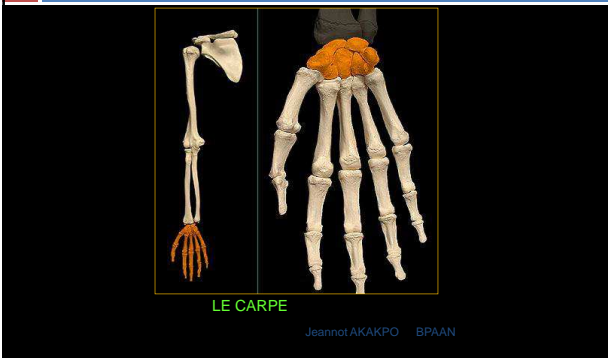

Les os de la main: le carpe



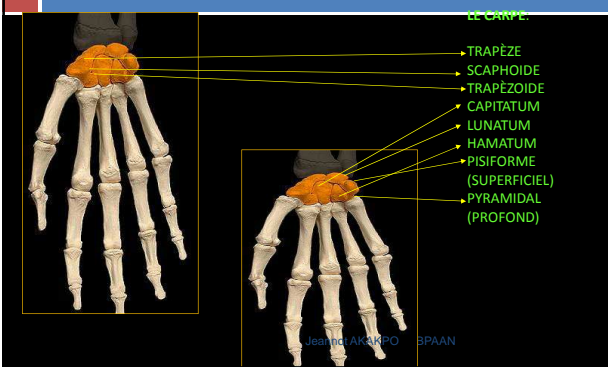

Les os du membre supérieur: le main



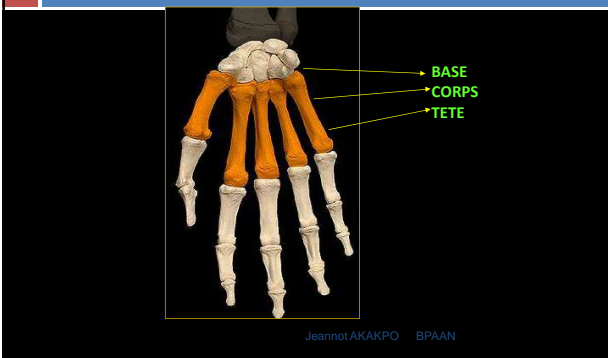

Les os de la main: le métacarpe



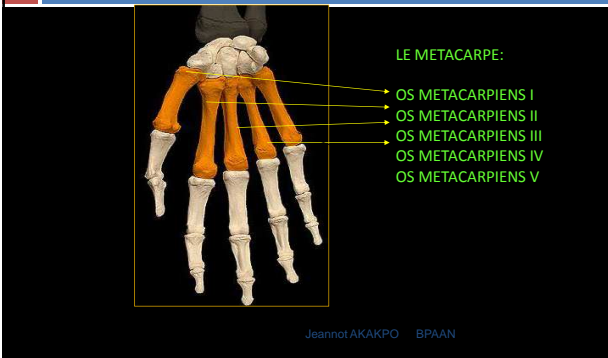

Les os de la main: les phalanges



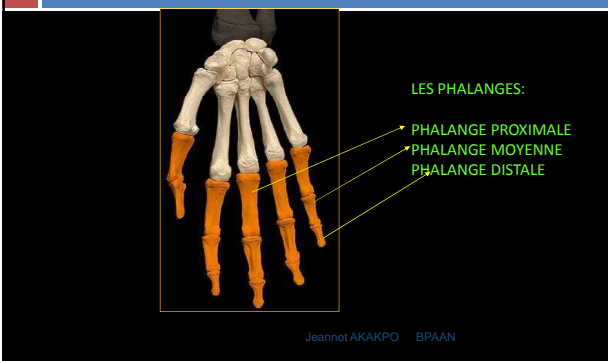

Les os du membre inférieur.



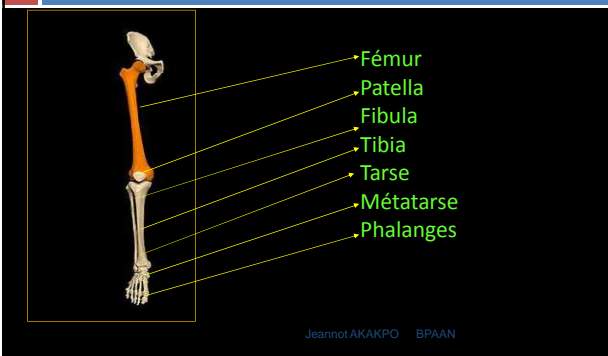

Les os du membre inférieur: la cuisse



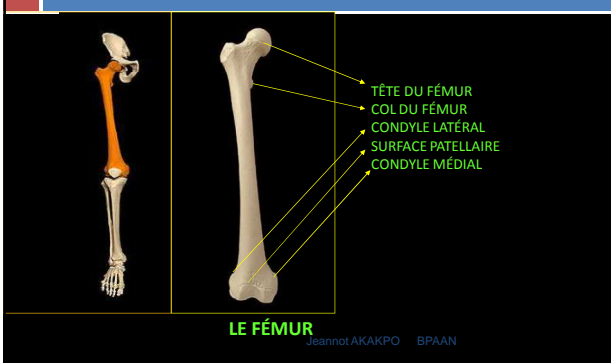

Les os du membre inférieur: la jambe



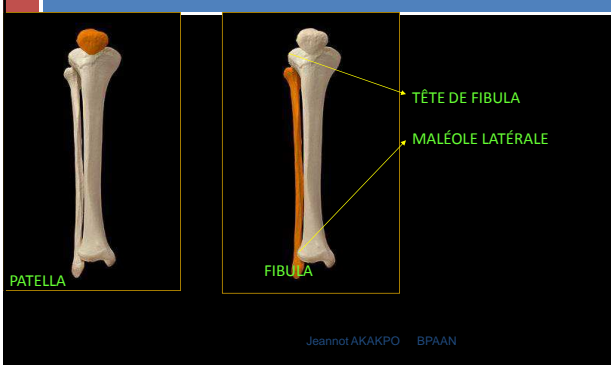

Les os du membre inférieur: la jambe



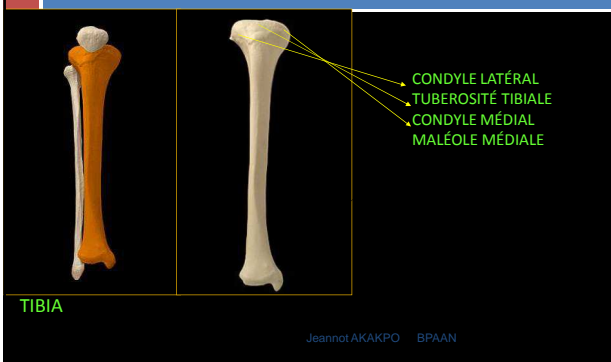

Les os du membre inférieur: le pied



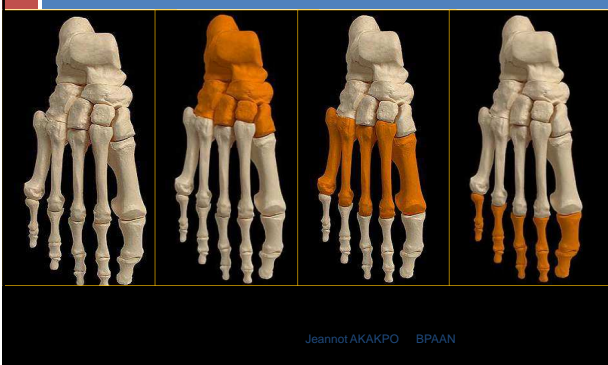

Les os du membre inférieur: le pied



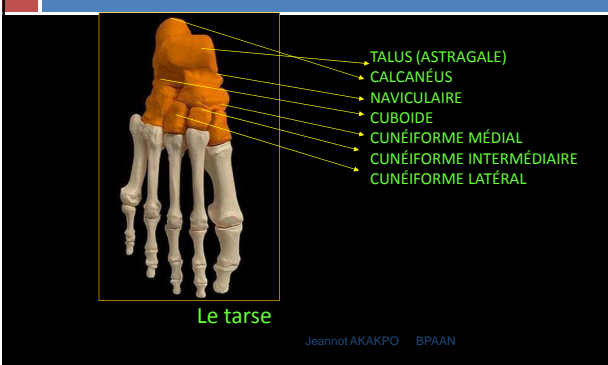

Les os du membre inférieur: le pied



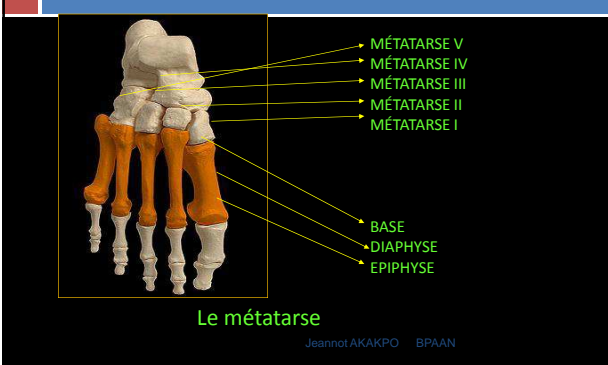

Les os du membre inférieur: le pied

